J GIRON – P FAJADET

F, 50 ans

Mélanome (bras gauche)
connu et surveillé

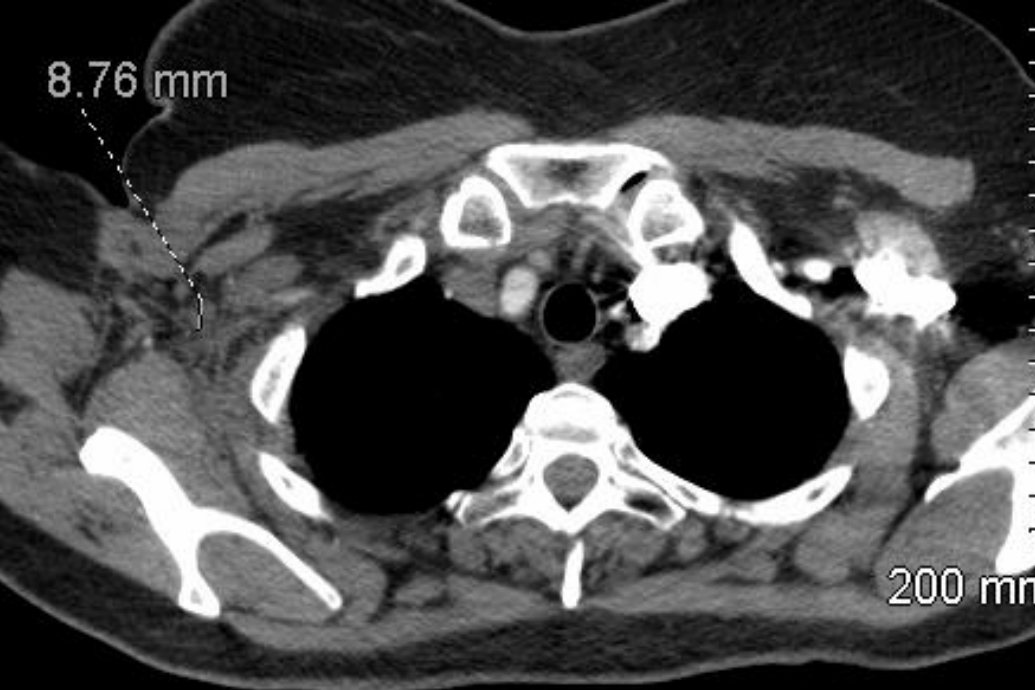

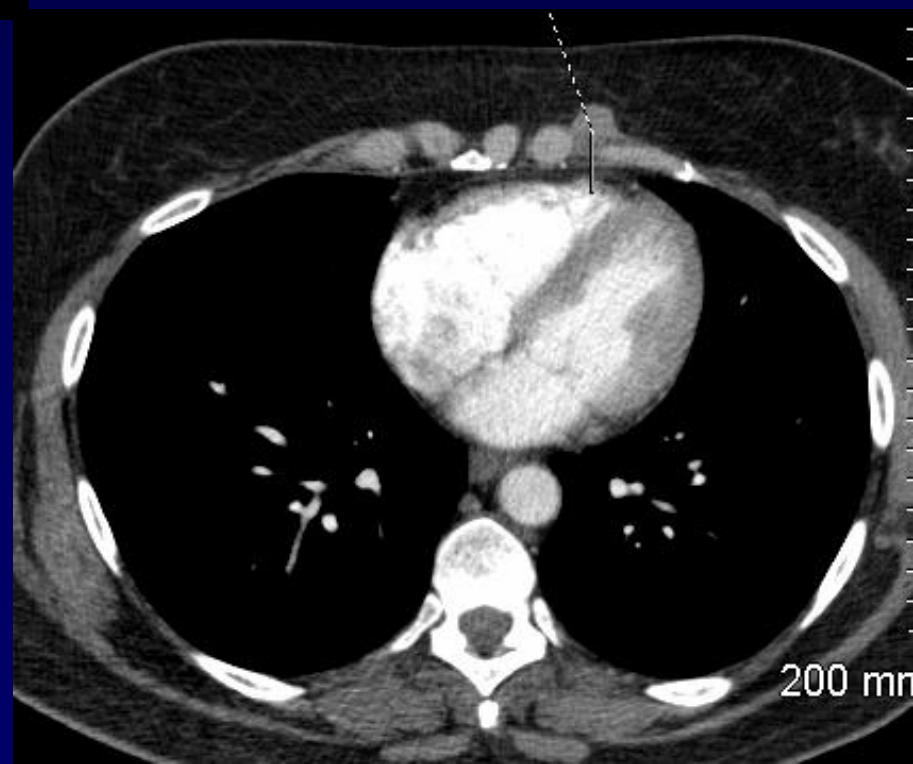

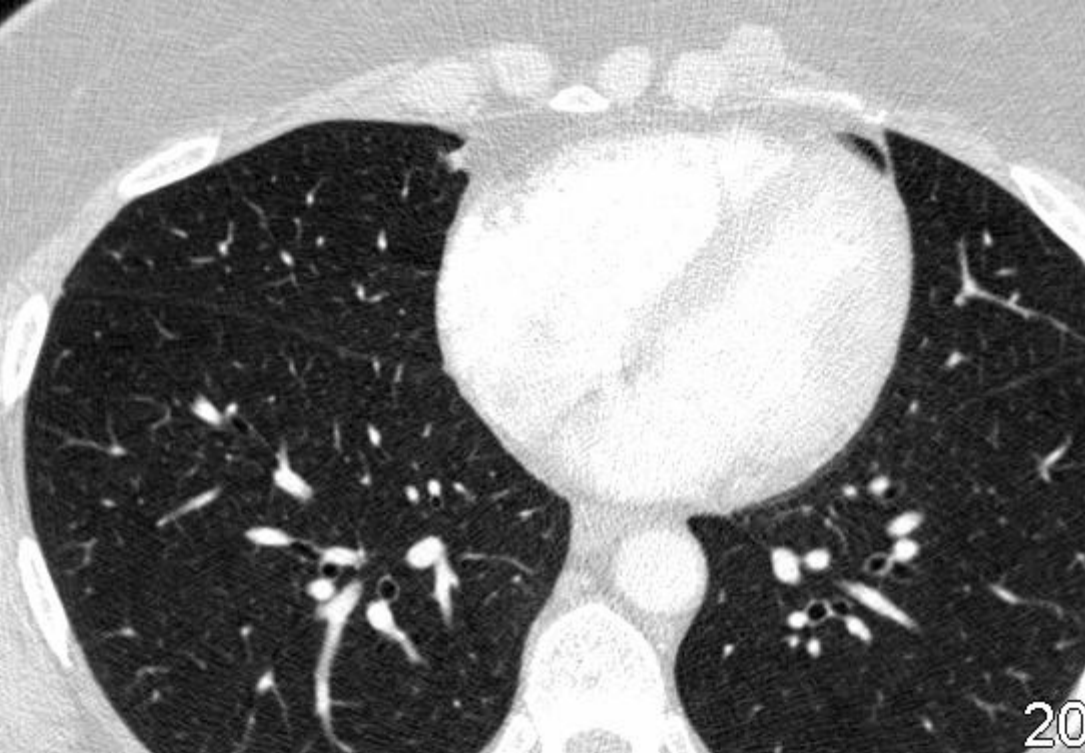

20

Max: 115 (HU)
5 StDv: 16.31 (HU)







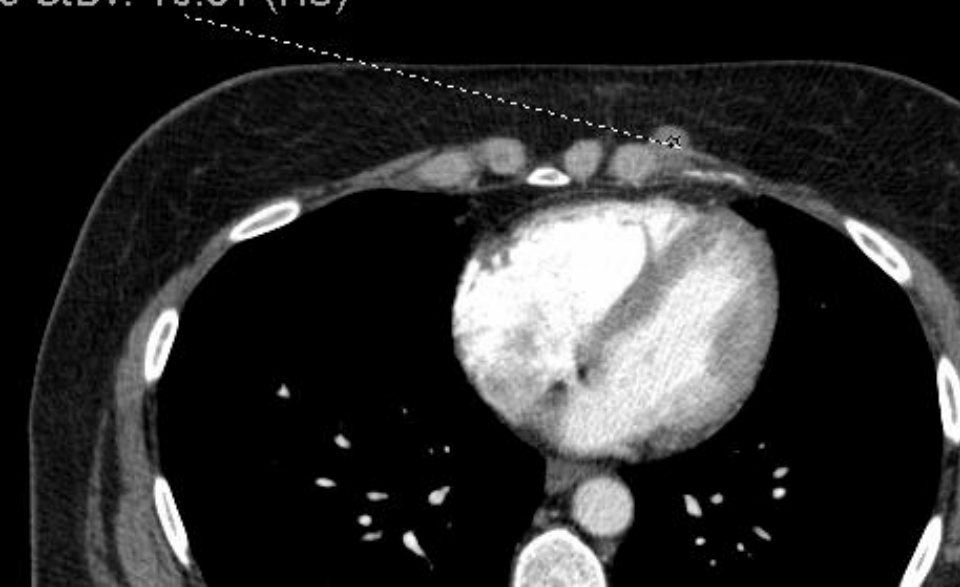

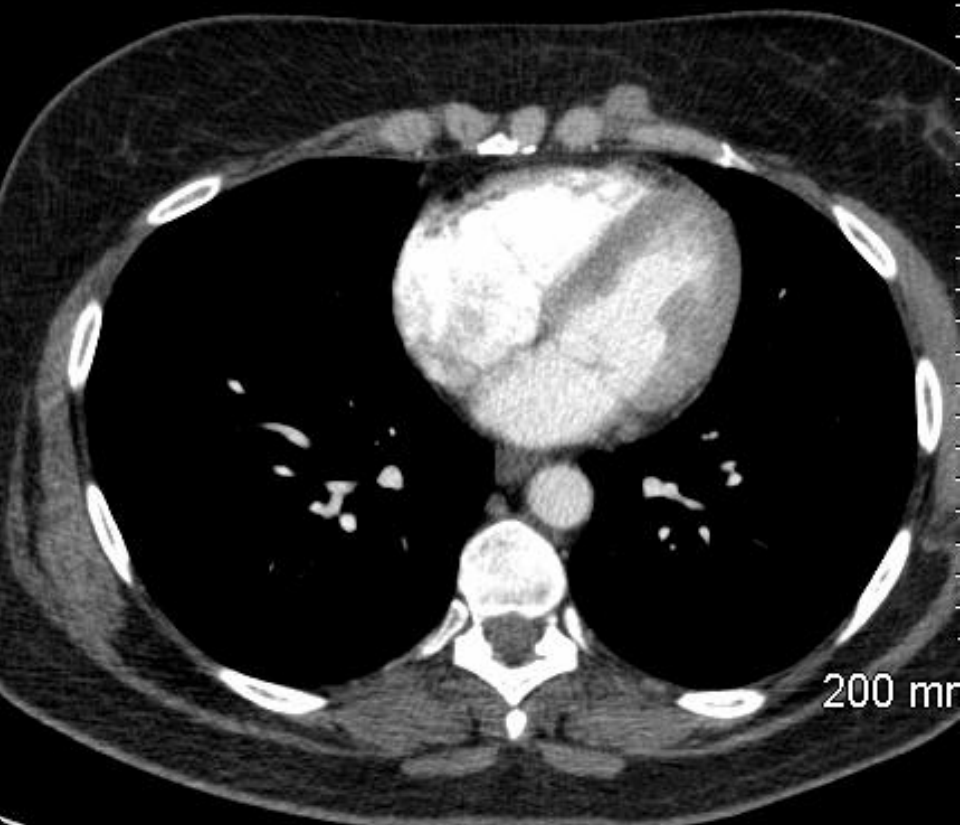

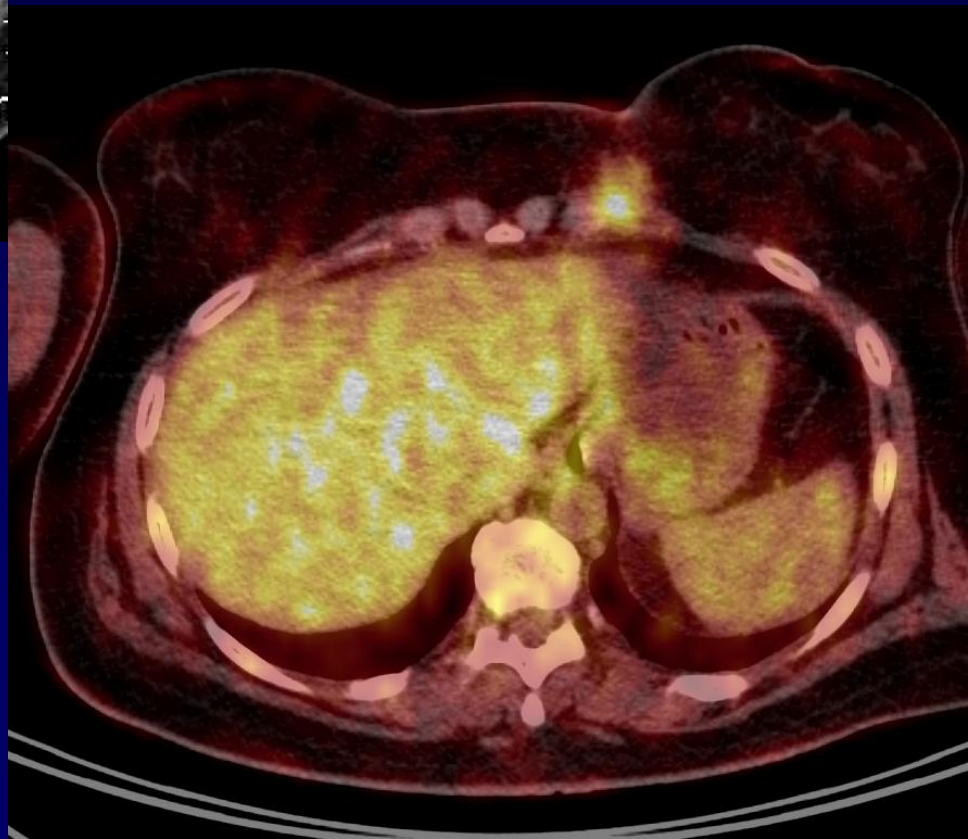

DIAGNOSTIC ?



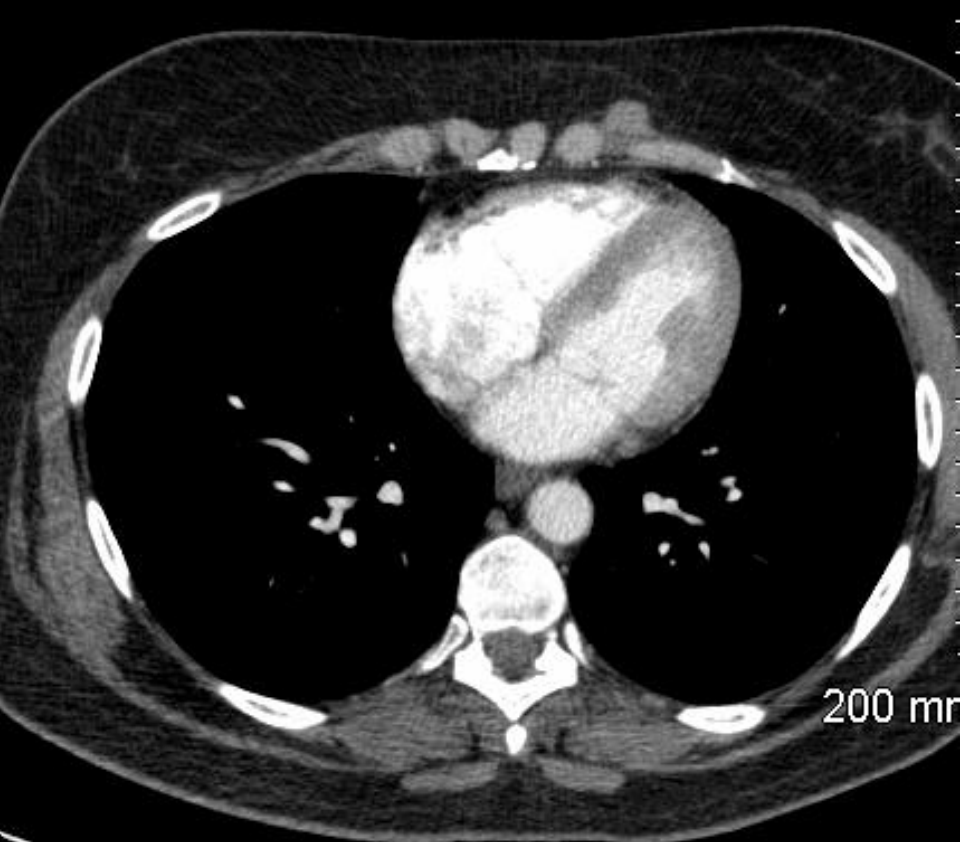

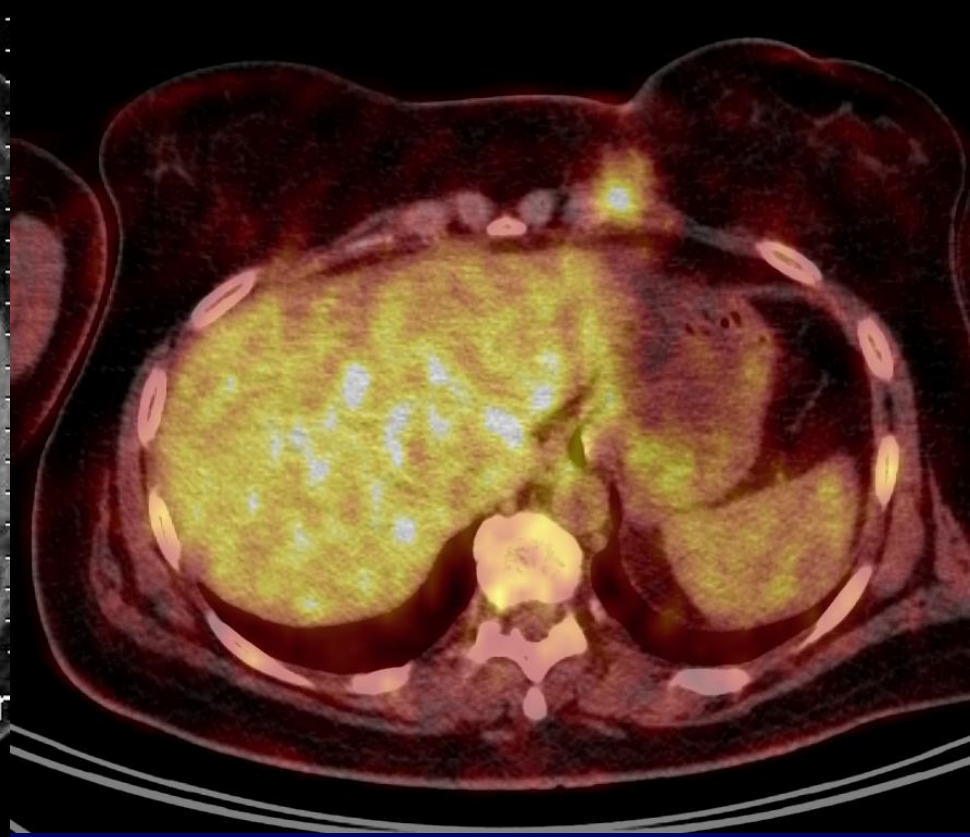

**HYPER VASCULAIRE
(110 UH)**

AVIDITE / PET



Diagnostic

**Métastase (unique ? Ou première ?)
De Mélanome**